CME Article

Clinics in diagnostic imaging (121)

Poonam Y, Ashu S, Rohini G

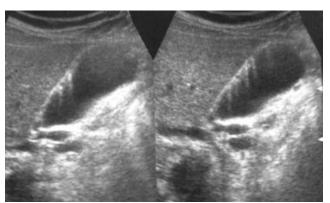

Fig. I US image of the gallbladder.

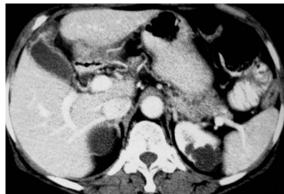

Fig. 2 Axial CT image of the gallbladder.

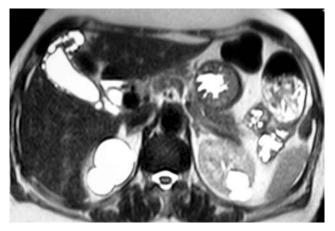

Fig. 3 (a) Pre-meal and (b) post-meal axial HASTE MR images.

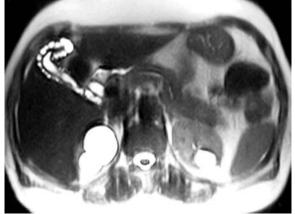

Department of Radiodiagnosis, All India Institute of Medical Sciences, Ansari Nagar, New Delhi 110029,

Poonam Y, MD Senior Resident

Ashu S, MD Assistant Professor

Rohini G, MD Senior Resident

Correspondence to: Dr Ashu Seith Tel: (91) 112 659 4868 Fax: (91) 112 686 2663 Email: ashubhalla1 @yahoo.com

CASE PRESENTATION

A 50-year-old obese woman was evaluated for episodic pain in the right hypochondrium. Physical examination of the patient was unremarkable. Ultrasonography (US) (Fig. 1) and computed tomography (CT) (Fig. 2)

were performed during the initial evaluation. Magnetic resonance (MR) imaging (Fig. 3) was subsequently performed. What do the US, CT and MR imaging show? What is the diagnosis?

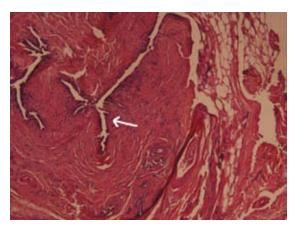

Fig. 4 Photomicrograph of the resected gallbladder specimen shows a Rokitansky-Aschoff sinus (arrow) (Haematoxylin & eosin, × 40).

IMAGE INTERPRETATION

On US, comet tail artifacts were noted, extending from the gallbladder wall, without any calculus in its lumen (Fig. 1). CT demonstrated thickened gallbladder walls, with low attenuation areas within the wall, consistent with Rokitansky-Aschoff sinuses (Fig. 2). MR images confirmed diffuse adenomyomatosis, and showed rounded foci with high signal intensity, indicating bile within the thickened gallbladder wall, a condition described as the "pearl necklace sign" (Fig. 3a). This finding was seen more prominently in the post-meal study (Fig. 3b). Incidentally-detected bilateral simple renal cysts were also observed on imaging.

DIAGNOSIS

Gallbladder adenomyomatosis.

CLINICAL COURSE

The patient underwent laparoscopic cholecystectomy with an uneventful postoperative recovery. Histopathological examination confirmed the diagnosis of adenomyomatosis (Fig. 4).

DISCUSSION

Adenomyomatosis is an acquired, benign and degenerative condition of the gallbladder mostly seen in adults. It is characterised by mucosal proliferation with invaginations and diverticula penetrating into the thickened muscular layer (Rokitansky-Aschoff sinuses). It has been observed in 2%–5% of the cholecystectomy specimens. (1) Most of the patients with adenomyomatosis remain asymptomatic, and the diagnosis is usually an incidental finding, either on US performed for the detection of stones, or by histological examination of surgical gallbladder specimens. Only occasionally does

adenomyomatosis not associated with cholelithiasis cause right upper quadrant pain. Adenomyomatosis consists of three types: focal, segmental and diffuse. Segmental adenomyomatosis has a higher risk of developing into gallbladder carcinoma, especially in the fundal region of elderly patients. Nabatame et al reported a higher incidence of epithelial metaplasia in the fundal mucosa of segmental adenomyomatosis than in the neck mucosa. This finding explains the risk of increased carcinogenesis in the fundal mucosa of segmental adenomyomatosis.

US is a sensitive modality for the diagnosis of gallbladder adenomyomatosis, but this method has a high interobserver variability because of its dependence on the operator's skill. On US, adenomyomatosis is seen as a diffuse or segmental thickening of the gallbladder wall with reverberation artifacts (comet tails). (3) Reverberation artifacts are produced when the sound reverberating within each fluid space (Rokitansky-Aschoff sinuses) echo repeatedly off the gallbladder wall.

The use of CT and MR imaging for the diagnosis of gallbladder adenomyomatosis has also been described. On CT, a thickened gallbladder wall is observed, along with intramural fluid attenuation and non-enhancing areas suggestive of Rokitansky-Aschoff sinuses within the wall. (4) MR imaging not only helps in definitive diagnosis of adenomyomatosis by confirming the presence of Rokitansky-Aschoff sinuses, but also differentiates it from gallbladder carcinoma. (4,5) On MR imaging, diffuse adenomyomatosis displays features of the "pearl necklace sign". The original description of the visualisation of the "pearl necklace sign" was made on MR cholangiopancreatography, and was described by Haradome et al.⁽⁶⁾ The sign is described as small, rounded, high signal intensity foci representing Rokitansky-Aschoff sinuses within the thickened wall of gallbladder. This sign is highly specific for adenomyomatosis.

ABSTRACT

Adenomyomatosis of the gallbladder is a condition of benign hyperplasia of unknown aetiology, characterised by local or diffuse thickening of the muscular layer, with invagination of the epithelium, forming Rokitansky-Aschoff sinuses. Magnetic resonance imaging features are specific and help in the definitive diagnosis of this condition. A 50-year-old obese woman presented with episodic pain in the right hypochondrium. Ultrasonogaphy, computed tomography and magnetic resonance imaging showed typical features of adenomyomatosis, which

was subsequently confirmed by laporascopic cholecystectomy.

Keywords: adenomyomatosis, gallbladder, Rokitansky-Aschoff sinuses

Singapore Med J 2008; 49(3): 262-265

REFERENCES

 Williams I, Slavin G, Cox A, Simpson P, de Lacey G. Diverticular disease (adenomyomatosis) of the gallbladder: a radiologicalpathological survey. Br J Radiol 1986; 59:29-34.

- Nabatame N, Shirai Y, Nishimura A, et al. High risk of gallbladder carcinoma in elderly patients with segmental adenomyomatosis of the gallbladder. J Exp Clin Cancer Res 2004; 23:593-8.
- 3. Franquet T, Bescos JM, Barberena J, Montes M. Acoustic artifacts and reverberation shadows in gallbladder sonograms: their cause and clinical implications. Gastrointest Radiol 1990; 15:223-8.
- Clouston JE, Thorpe RJ. Case report--CT findings in adenomyomatosis of the gallbladder. Australas Radiol 1991; 35:86-7.
- Yoshimitsu K, Honda H, Jime M, et al. MR diagnosis of adenomyomatosis of the gallbladder and differentiation from gallbladder carcinoma: importance of showing Rokitansky-Aschoff sinuses. Am J Roentgenol 1999; 172:1535-40.
- Haradome H, Ichikawa T, Sou H, et al. The pearl necklace sign: an imaging sign of adenomyomatosis of the gallbladder at MR cholangiopancreatography. Radiology 2003; 227:80-8.

SINGAPORE MEDICAL COUNCIL CATEGORY 3B CME PROGRAMME Multiple Choice Questions (Code SMJ 20083B)

		True	False
	estion 1. Adenomyomatosis:		
	Is a benign condition.		
	Is mostly observed in children.		
	May be seen in up to 50% of cholecystectomy specimens.		
(d)	Is symptomatic in the majority of patients.	Ш	Ш
Que	estion 2. Regarding the diagnosis of adenomyomatosis:		
(a)	Ultrasonography is a sensitive modality.		
(b)	Ultrasonography has a high interobserver variability.		
(c)	Comet tail artifacts are typically seen on ultrasound.		
(d)	MR imaging helps in differentiation from gallbladder carcinoma.		
Qu	estion 3. The "pearl necklace sign":		
(a)	Is observed on ultrasonography.		
(b)	Represents Rokitansky-Aschoff sinuses.		
(c)	Is highly specific for adenomyomatosis.		
	Has been described on computed tomography.		
Qu	estion 4. Regarding adenomyomatosis:		
(a)	It is a congenital condition.		
(b)	Three subtypes have been described.		
(c)	Diffuse variety has a higher risk of malignancy.		
(d)	Malignancy is commonly observed in young patients.		
Qu	estion 5. Rokitansky-Aschoff sinuses:		
(a)	Represent mucosal proliferation with invagination into the thickened muscular layer.		
(b)	Are seen as intramural fluid attenuation areas on computed tomography.		
(c)	Are observed on MR imaging as small, rounded, low signal intensity foci in the gallbladder wall.		
	Are more prominent on MR imaging done in the fasting state.		
	ctor's particulars: me in full:		
	CR number:Specialty:		
	ail address:		
(1) L addre	MISSION INSTRUCTIONS: og on at the SMJ website: http://www.sma.org.sg/cme/smj and select the appropriate set of questions. (2) Select your answers and prosess and MCR number. Click on "Submit answers" to submit. ULTS:		
May	nswers will be published in the SMJ May 2008 issue. (2) The MCR numbers of successful candidates will be posted online at www.sm 2008. (3) All online submissions will receive an automatic email acknowledgment. (4) Passing mark is 60%. No mark will be deducted the SMJ editorial office will submit the list of successful candidates to the Singapore Medical Council.		

 $Deadline \ for \ submission: (March\ 2008\ SMJ\ 3B\ CME\ programme): 12\ noon, 25\ April\ 2008.$